

Lower Extremity Radioanatomy

Dr. Mohammed H.Zeyad

**MBBS, JB Orth, MSc Orth, MSc An,
DBRM**

R
TH



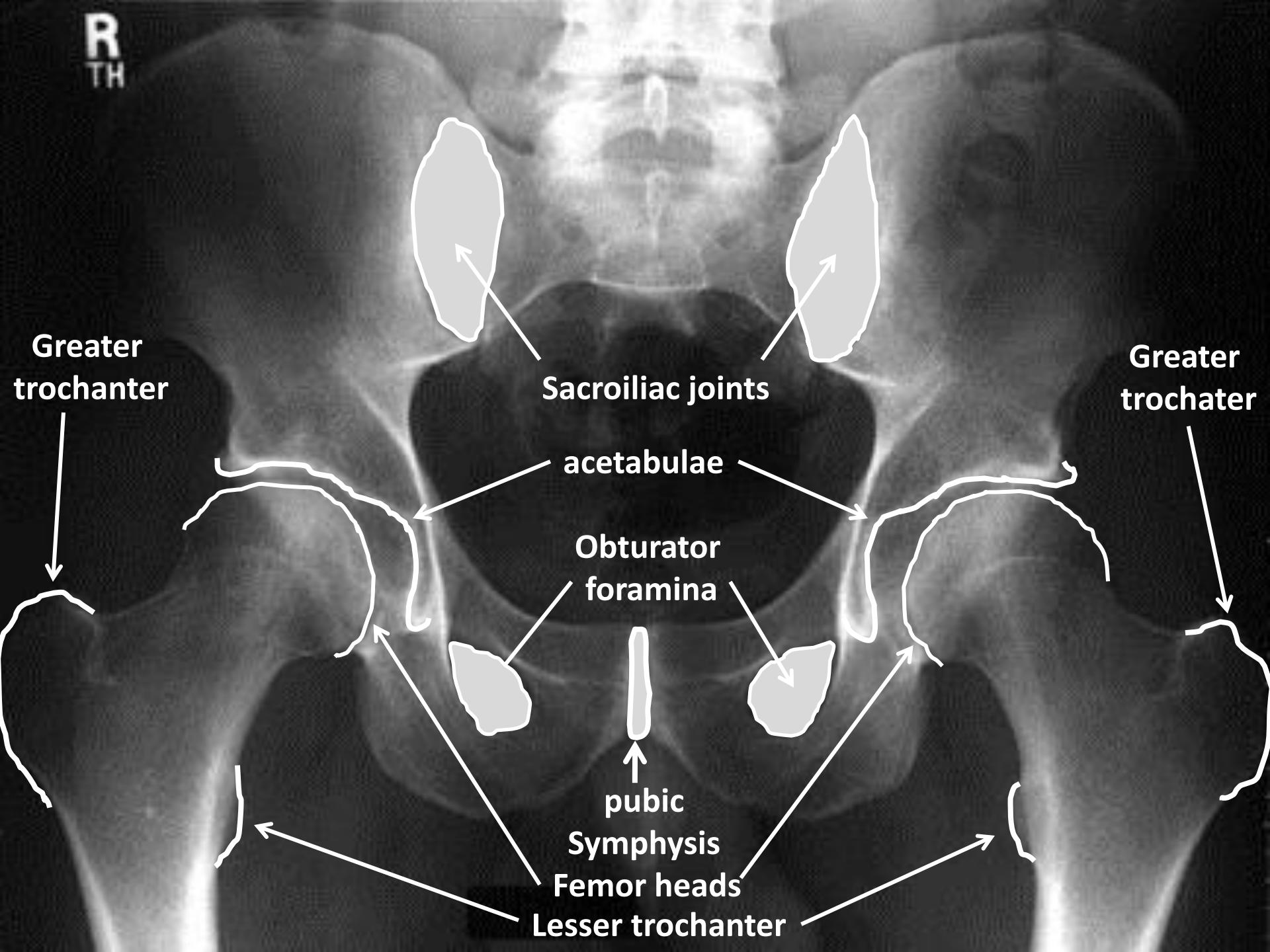

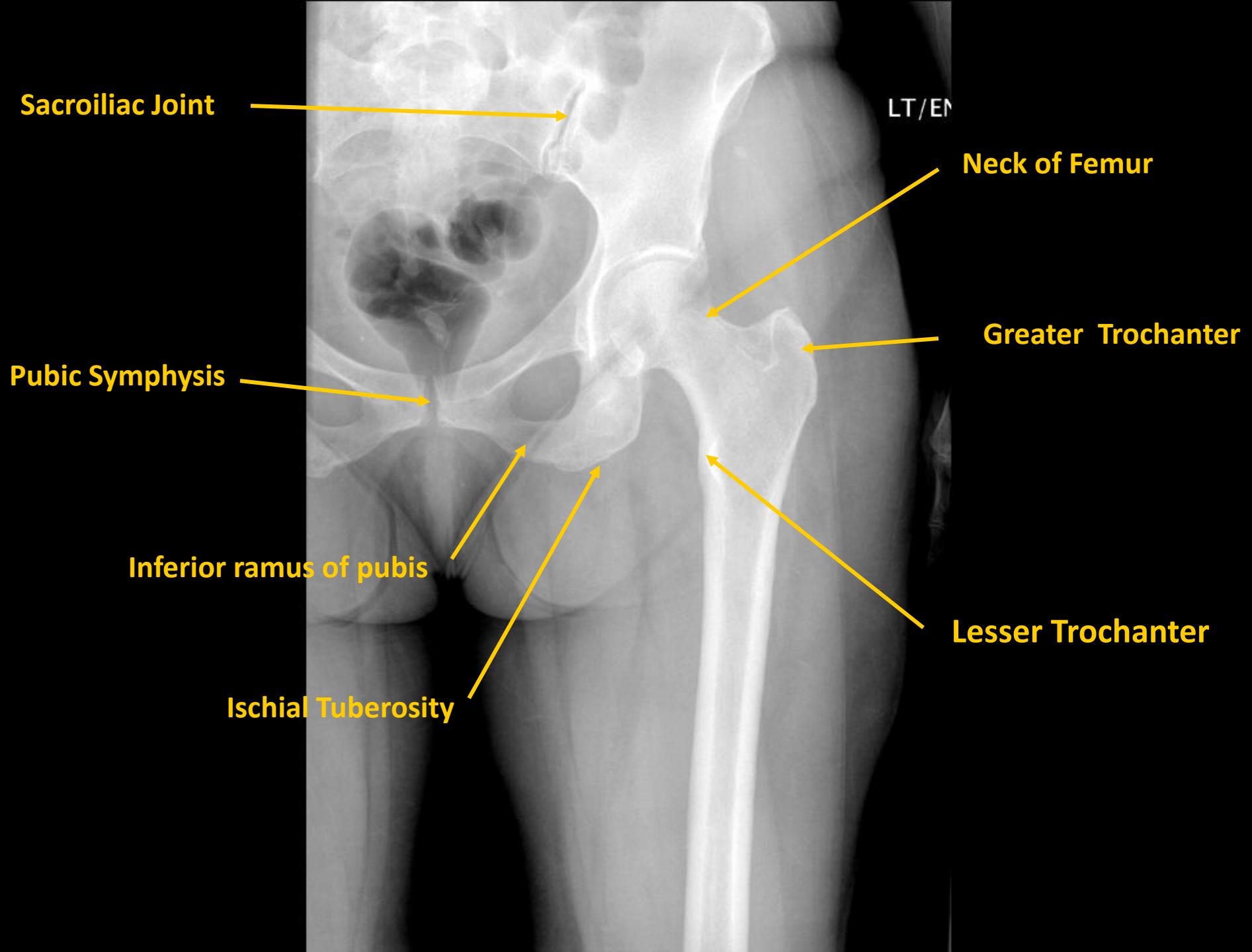

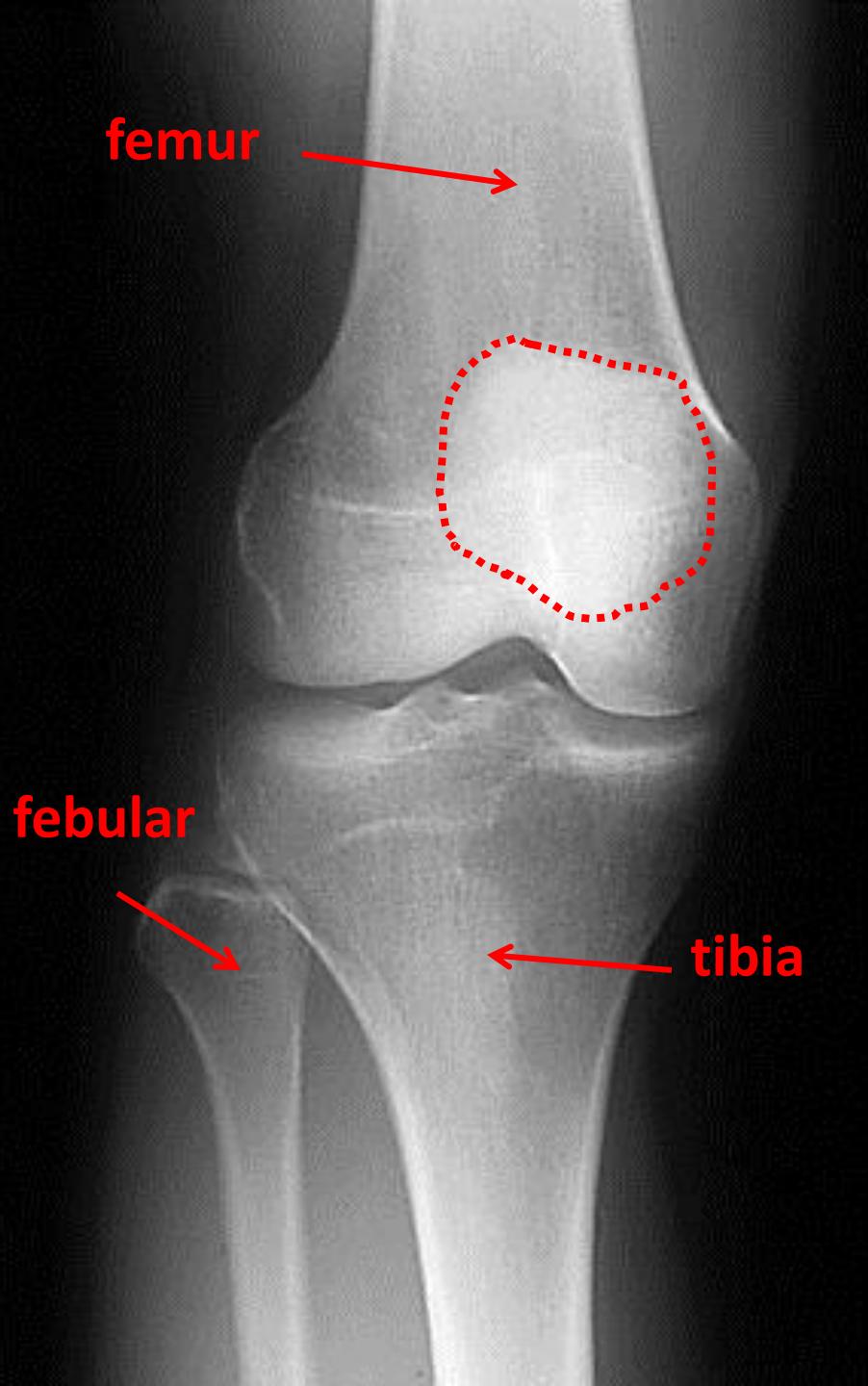

A black and white X-ray photograph of a knee joint. The femur is the upper bone, and the tibia is the lower bone. A red dotted circle highlights the articular surface of the femur. Red arrows point from the word "femur" to the femur and from the word "tibia" to the tibia.

femur

febular

tibia



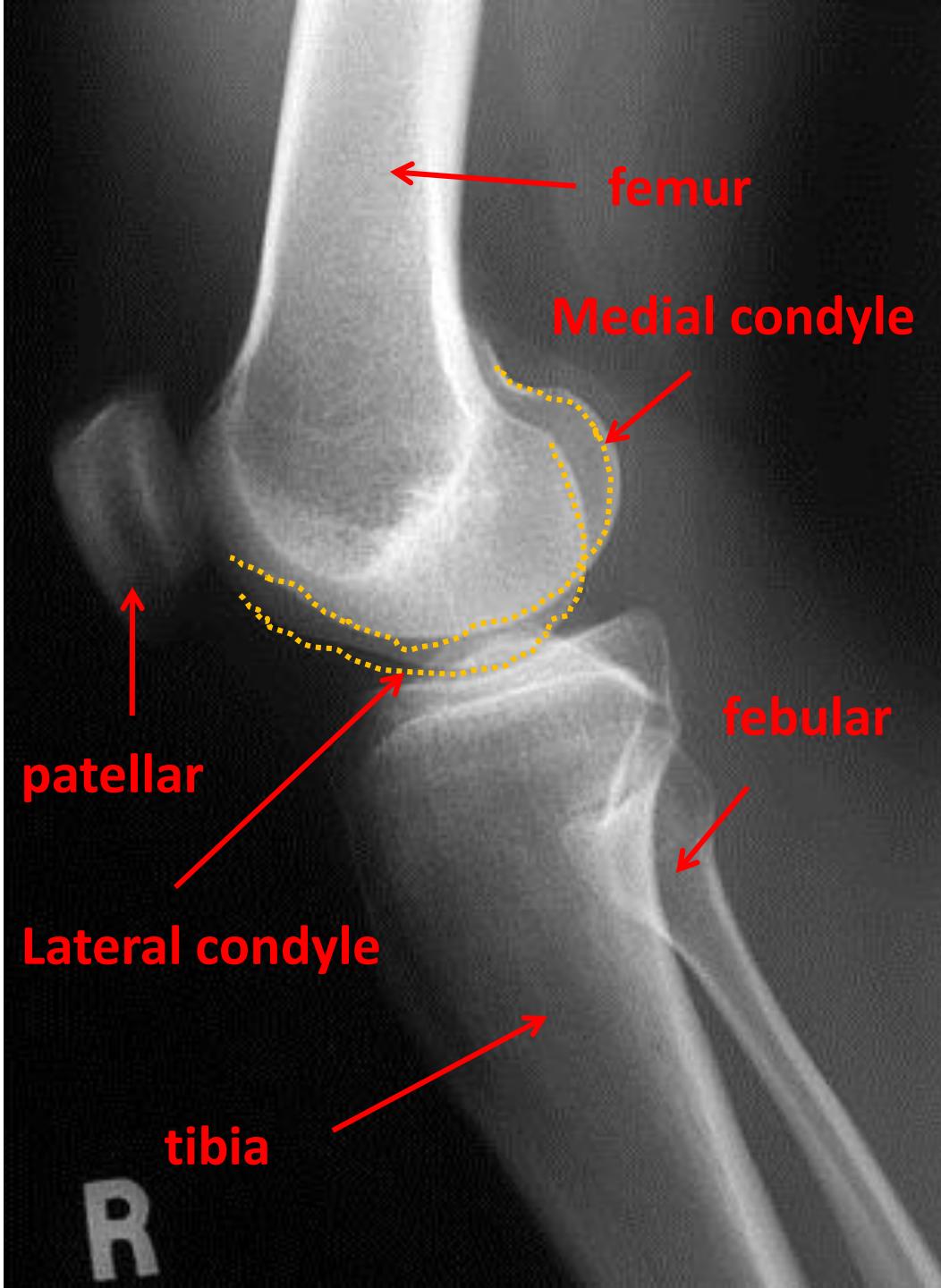

MRI of the knee: coronal plane



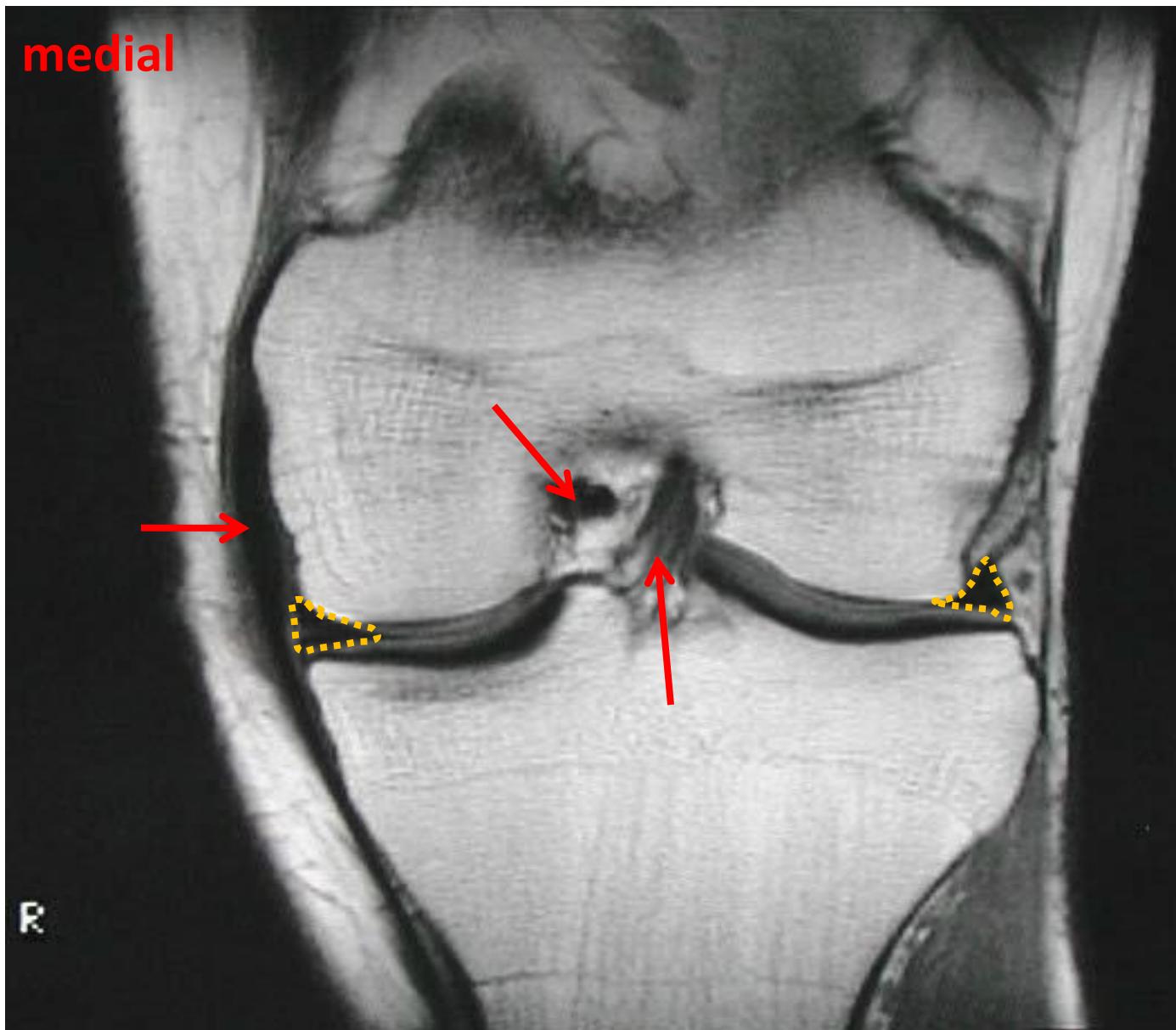

MRI of the knee: sagittal view



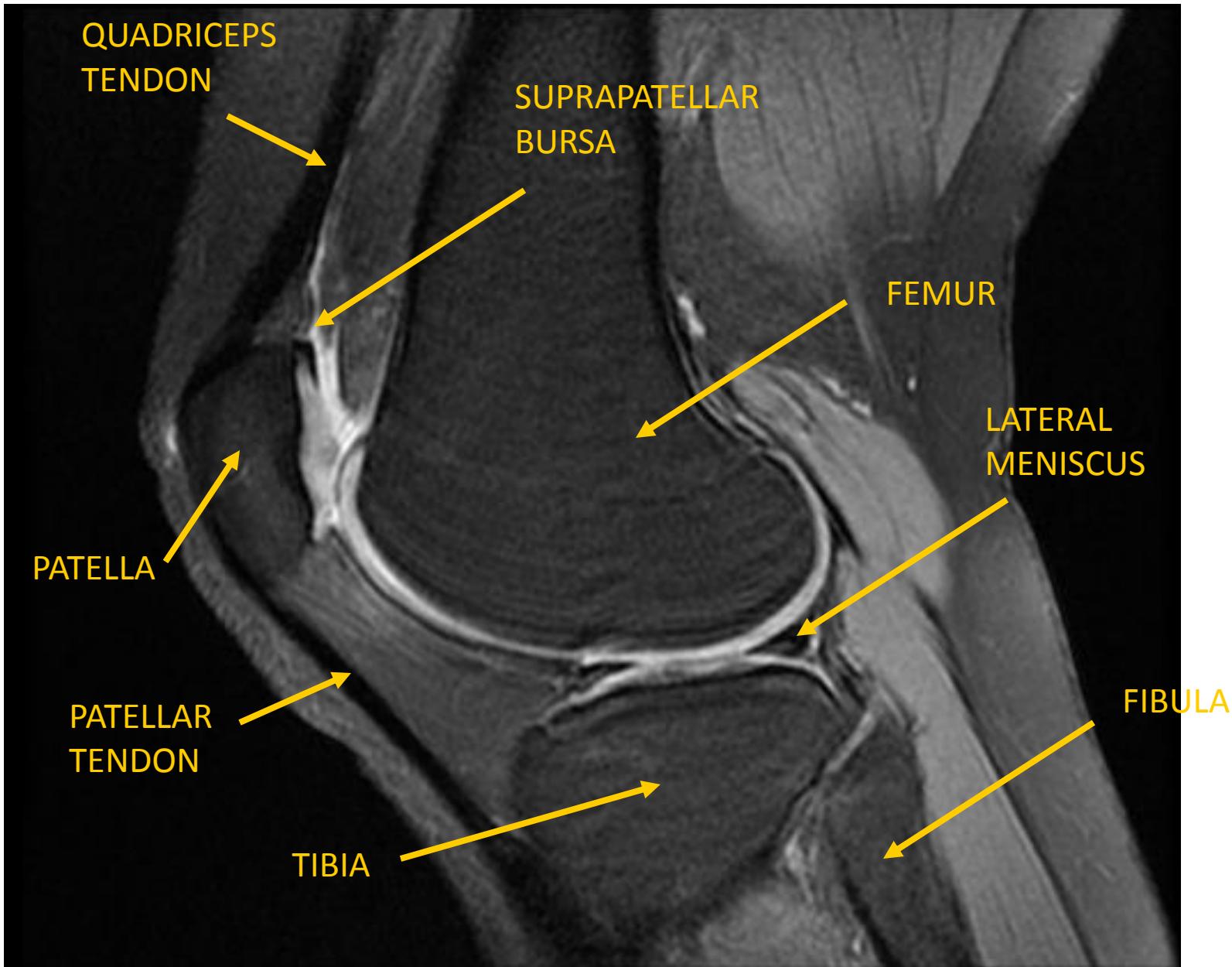

MRI of the knee: coronal plane 2

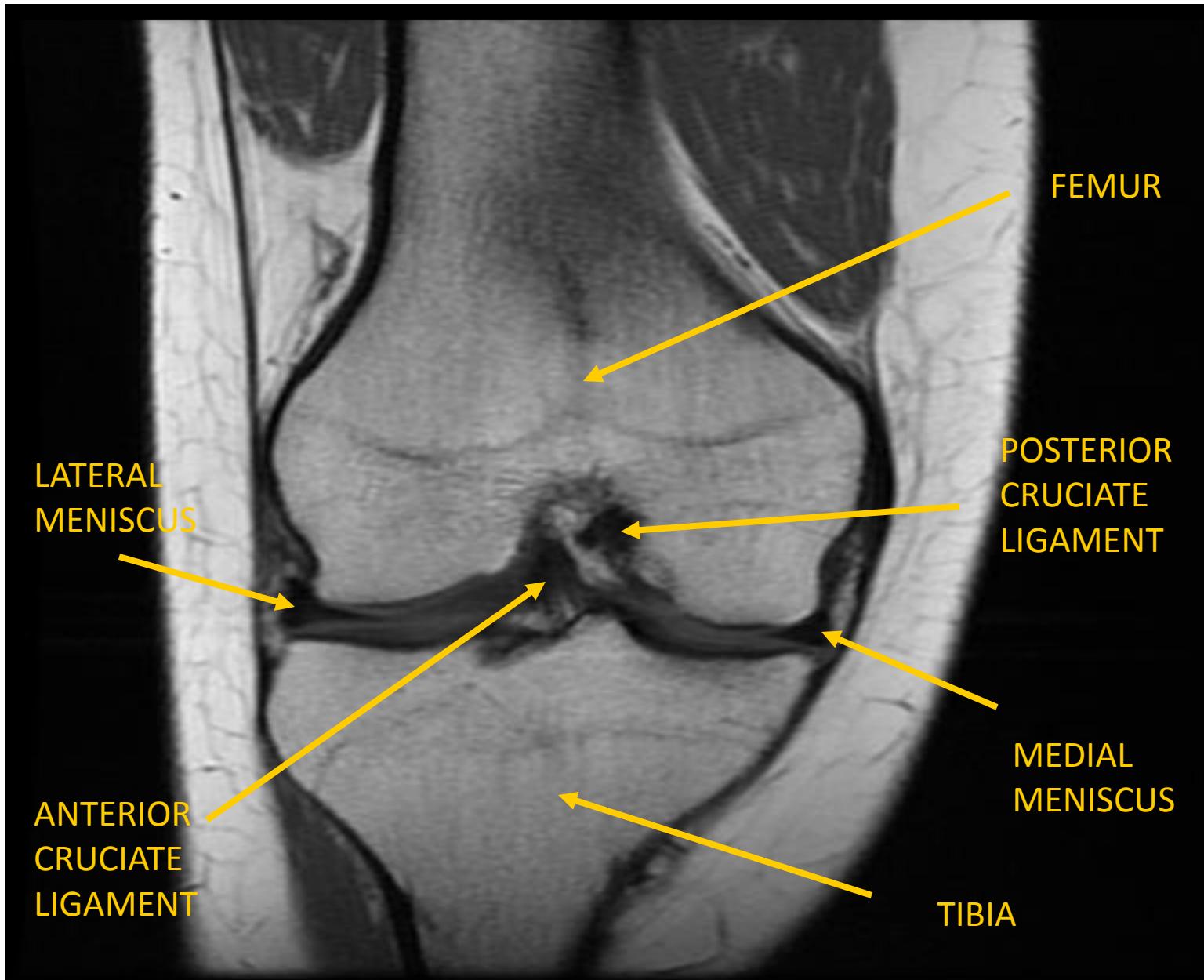

MRI of the knee: coronal plane 3

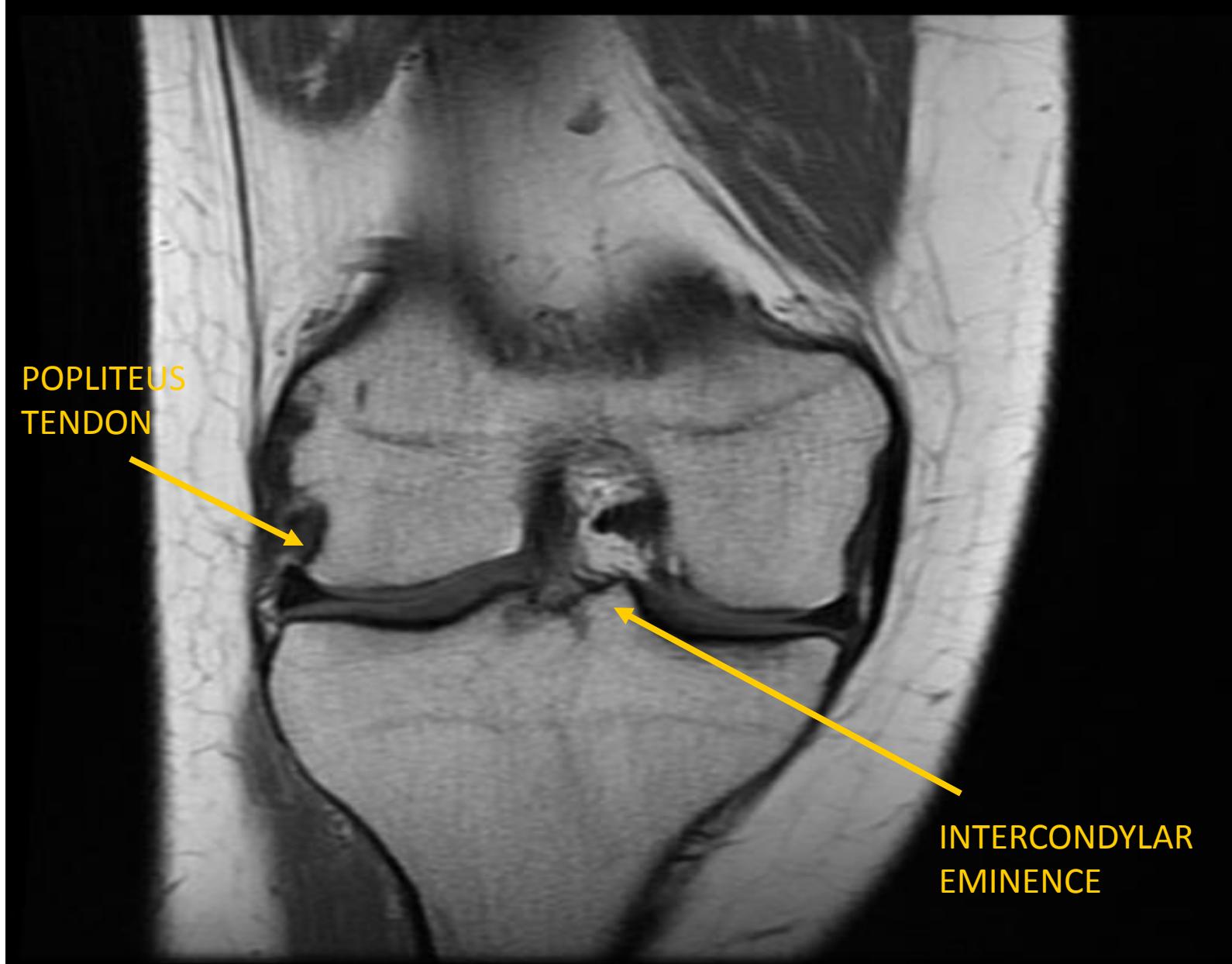

AP view of the leg & ankle



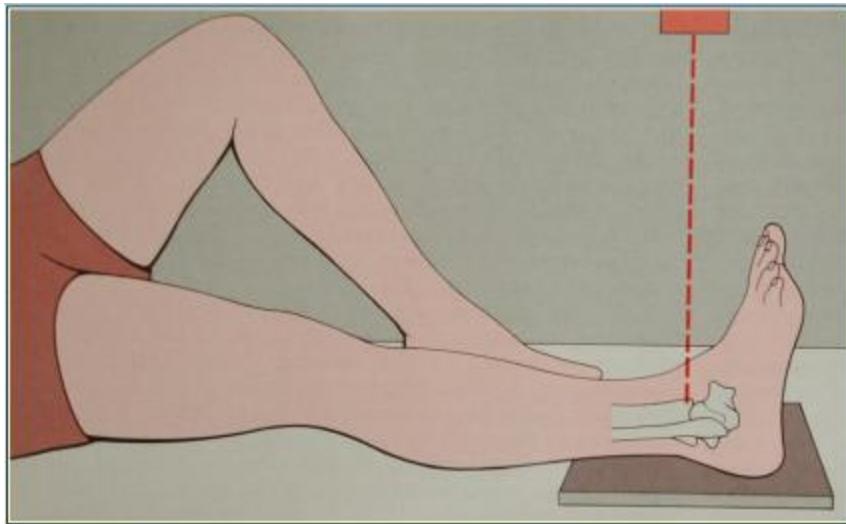

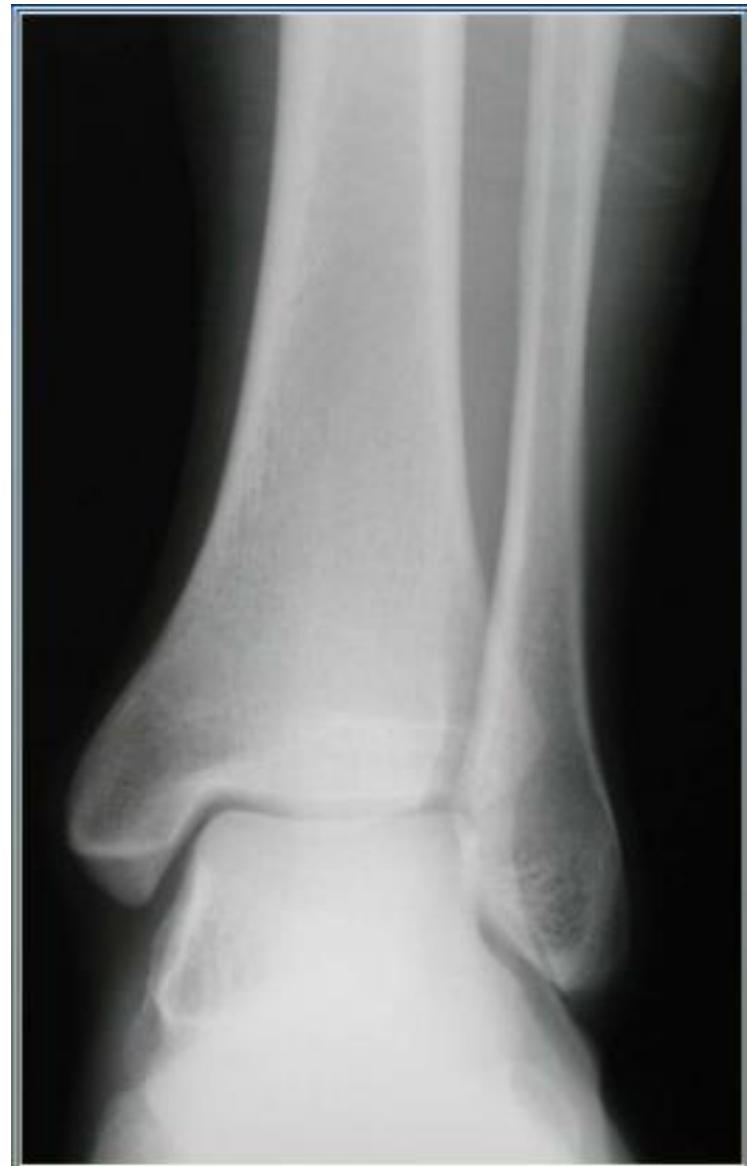

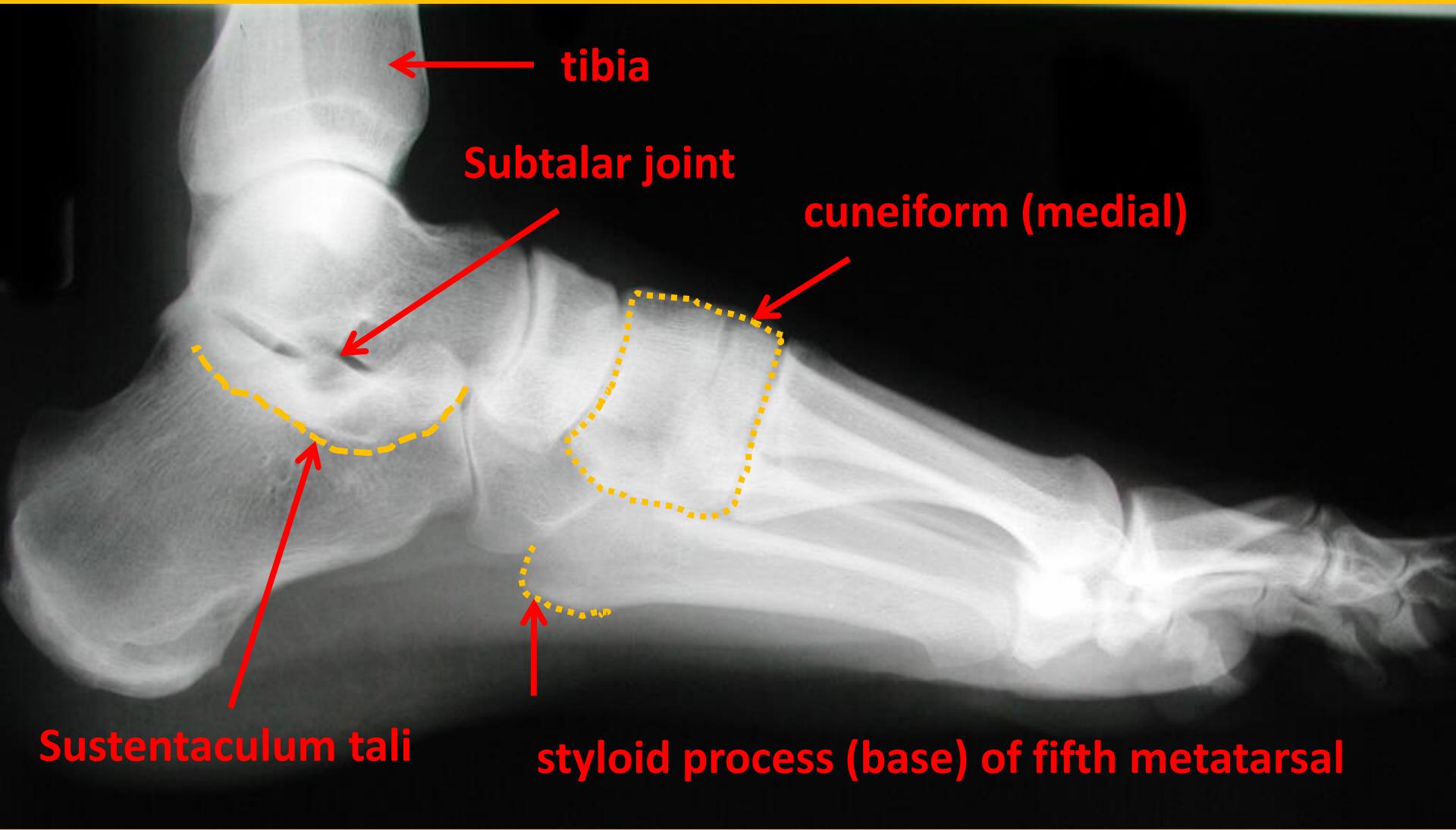

Dorsiplantar View of the Foot





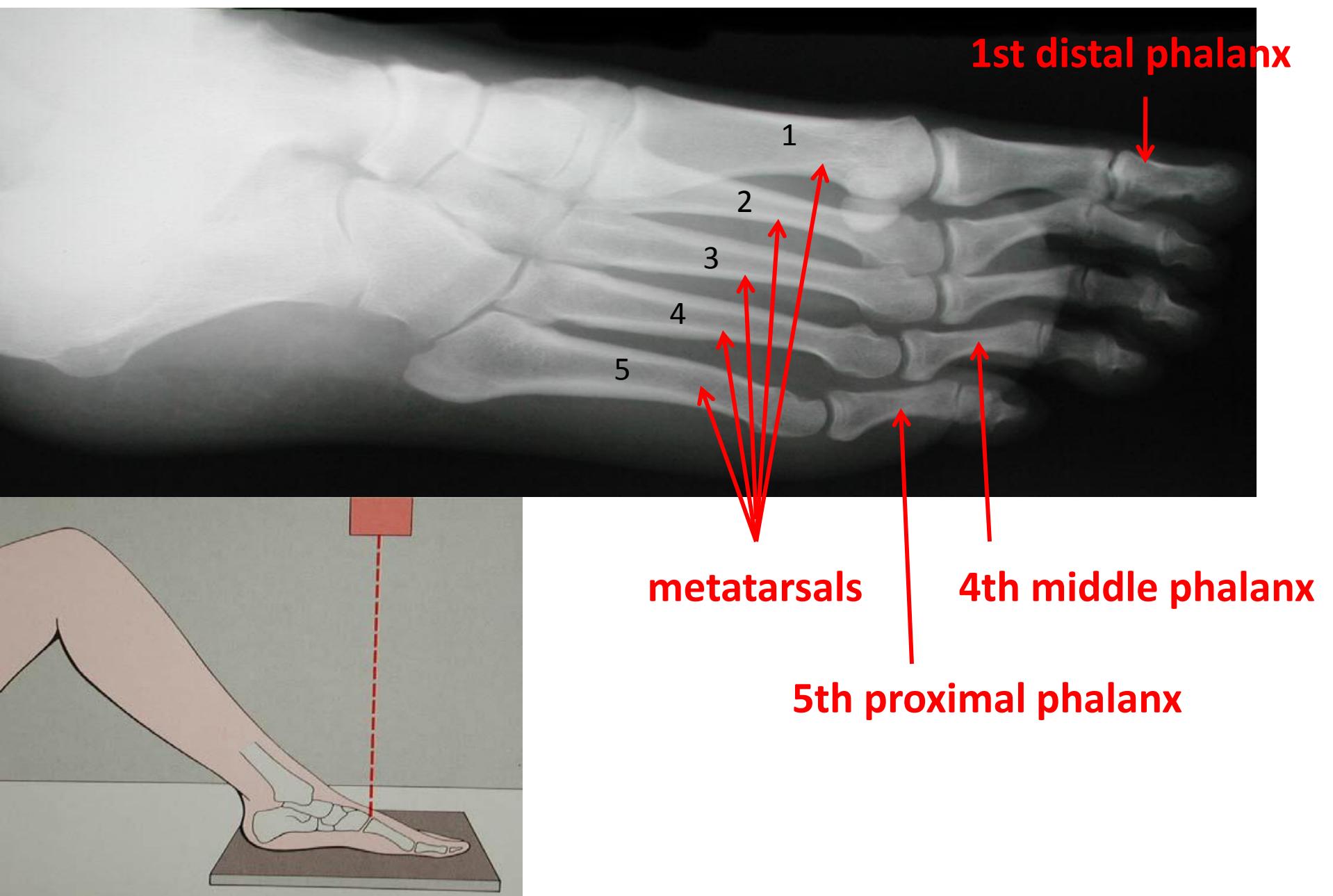

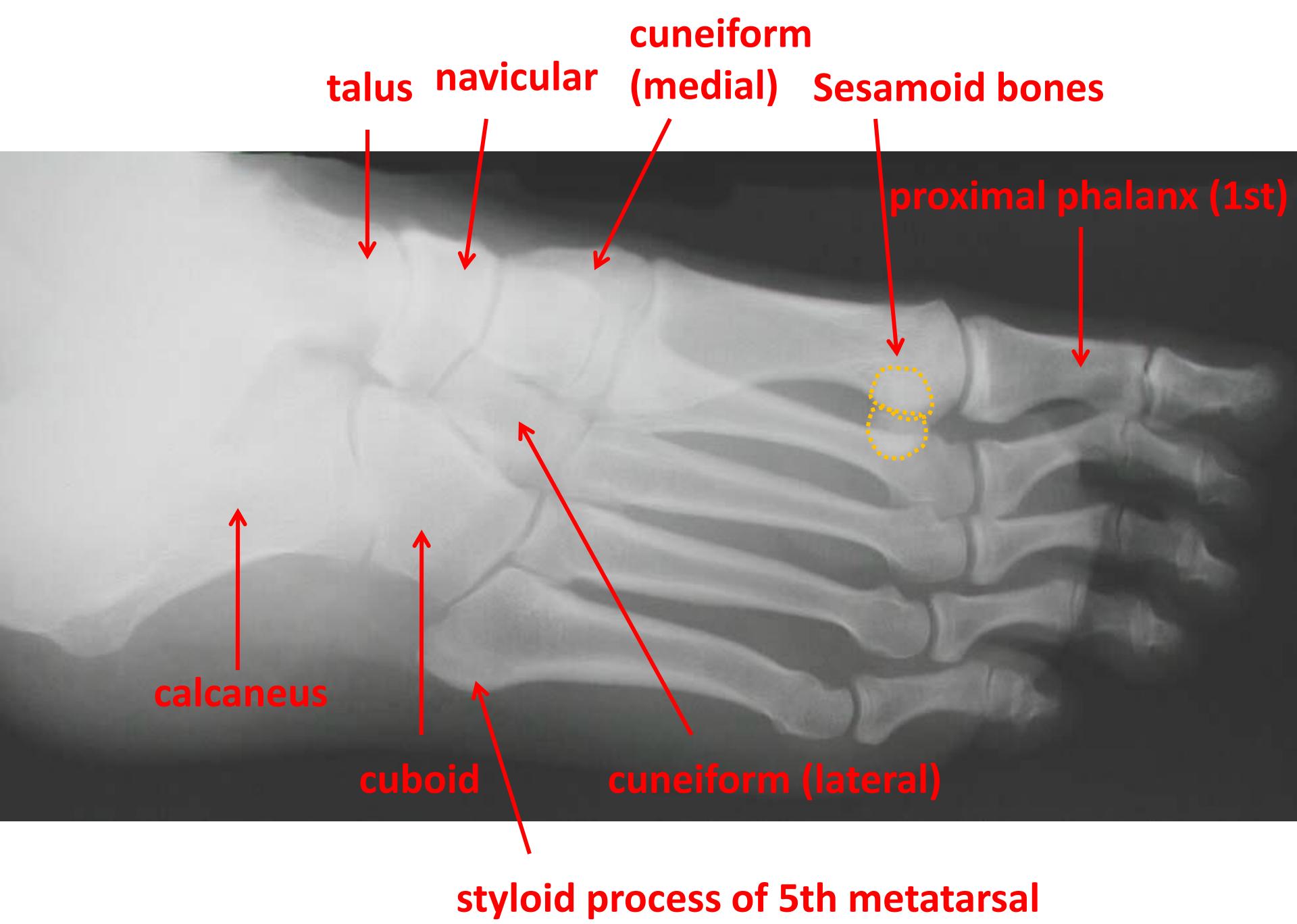

Tarsometatarsal (Lisfranc's) joints



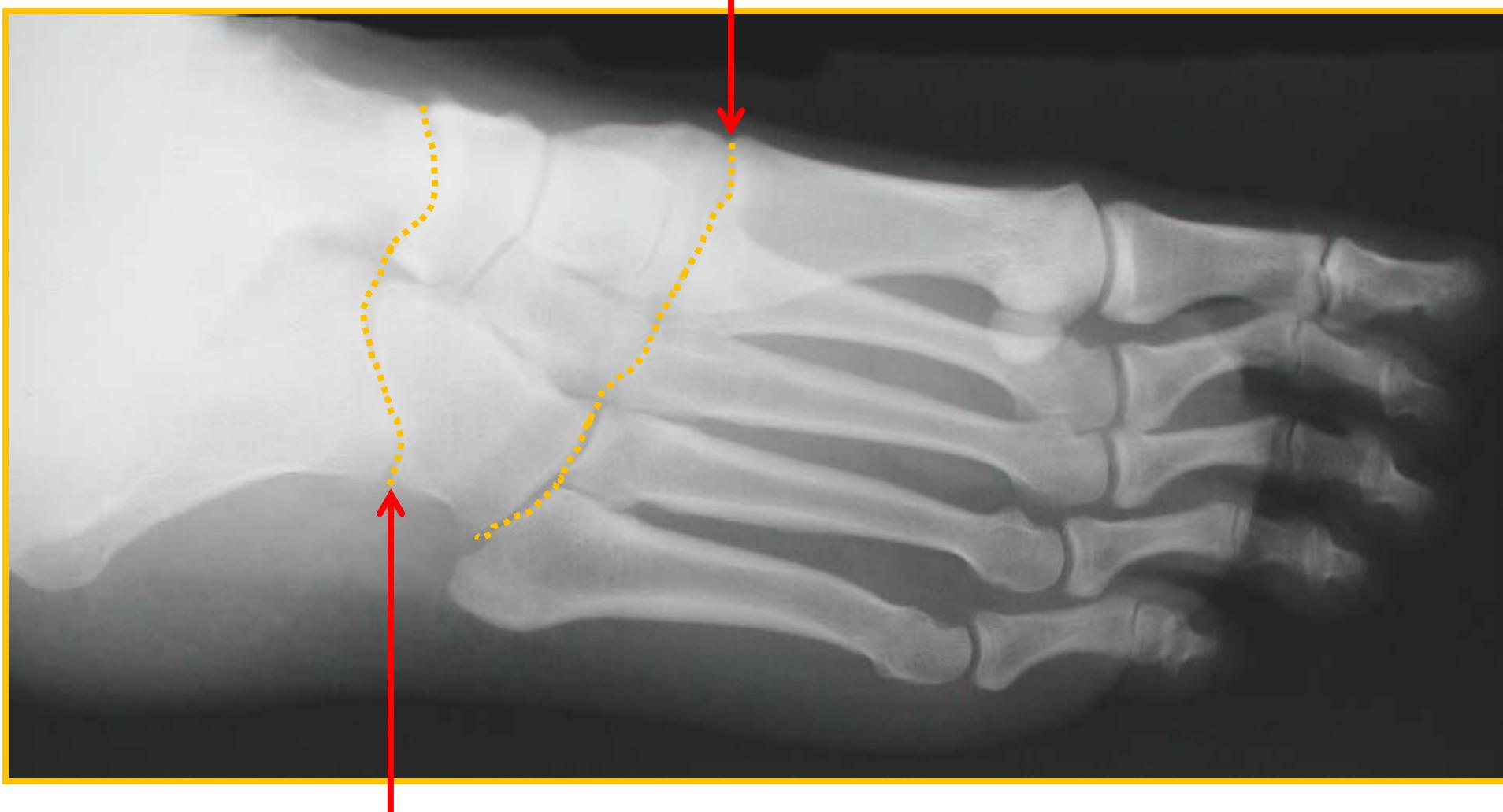

Intertarsal (Chopart's) joint