

PATHOLOGY

Sheet

Slide

Handout

Number

Subject

Lab

Doctor

Heyam Awad

Date: 00/00/2016

Price:

CNS pathology

LAB 1

Dr Heyam Awad

FRCPath

2017

Red neurons



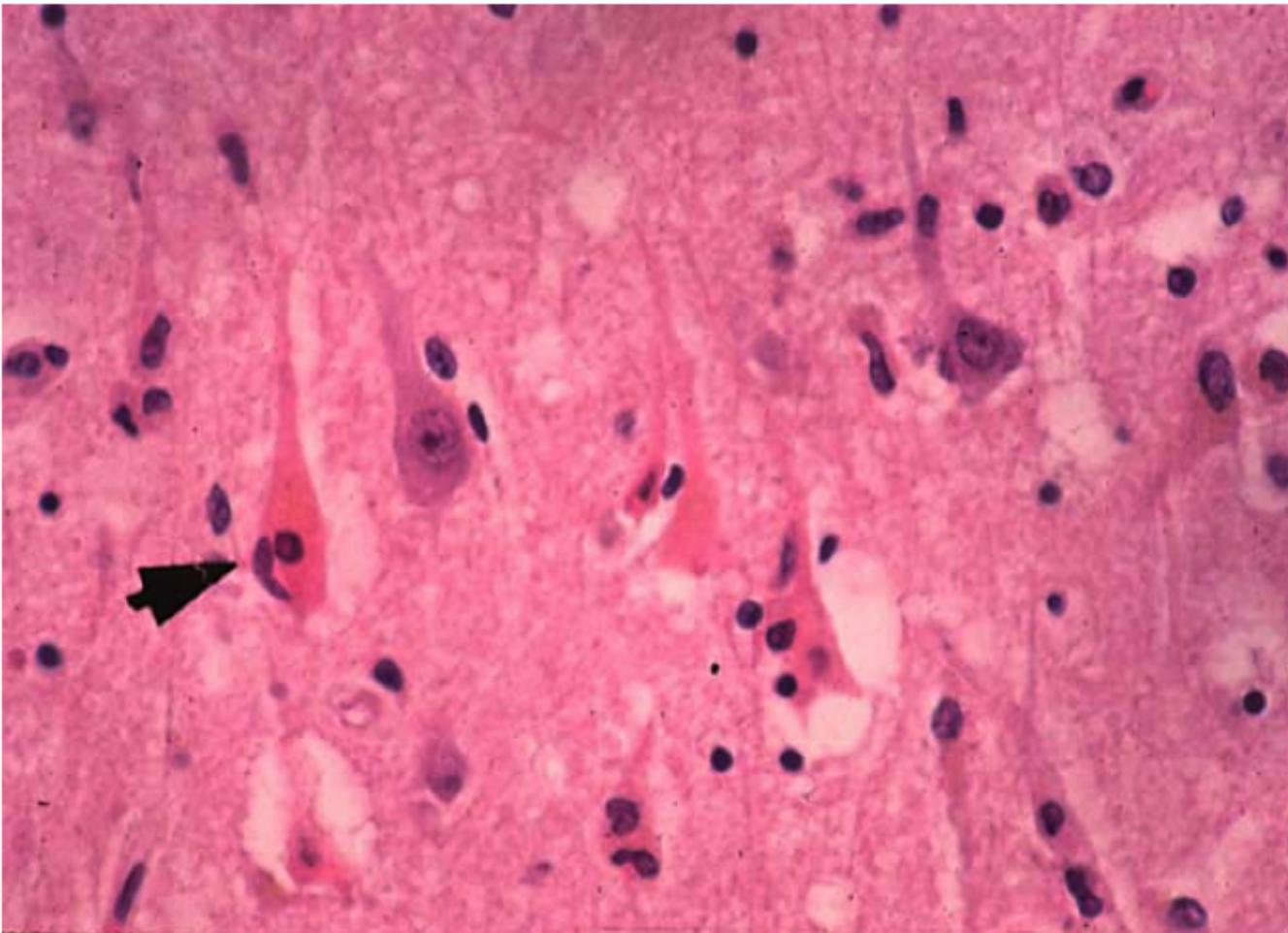

gemistocytes



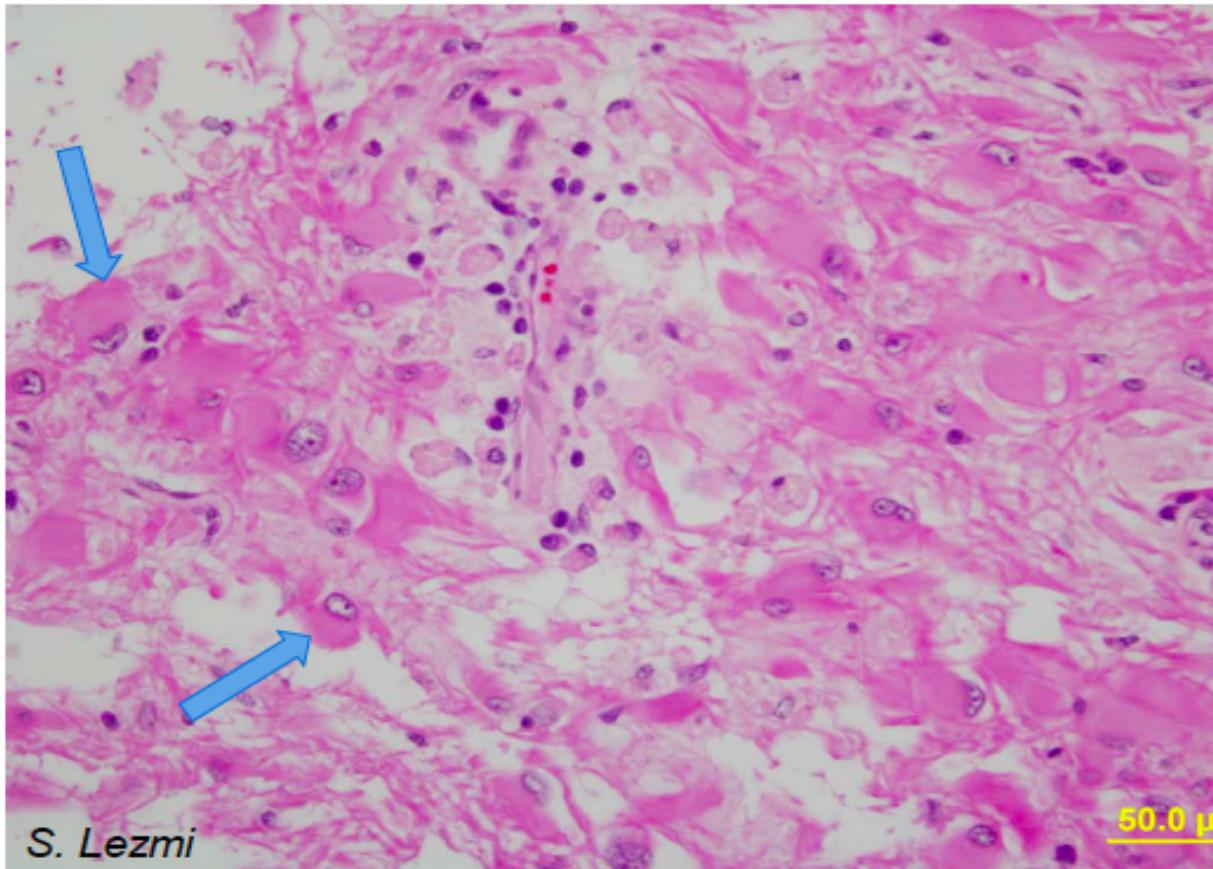

gemistocytes



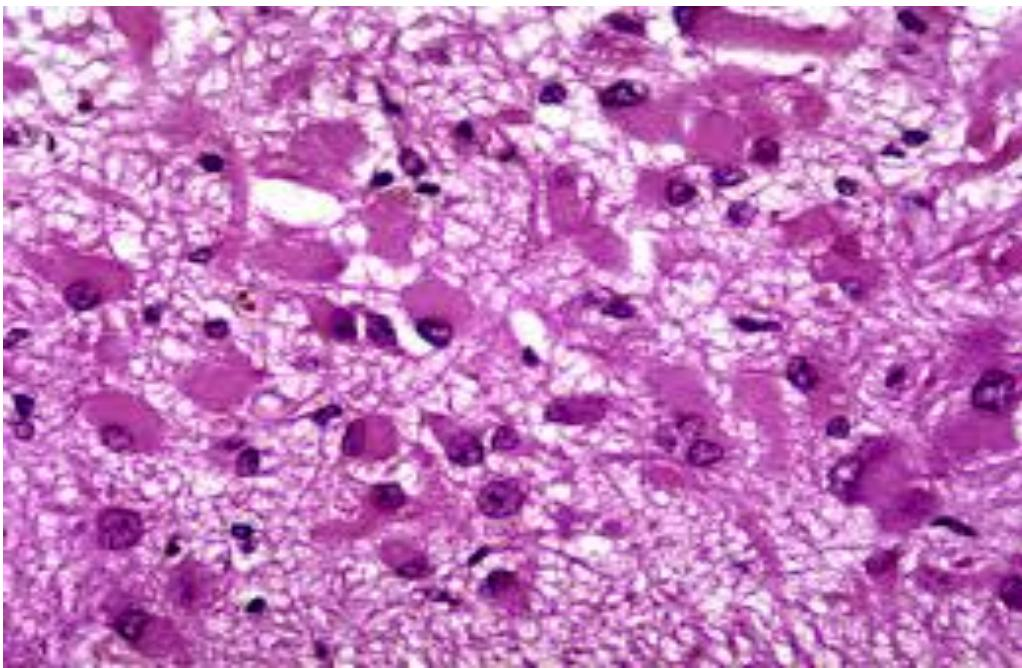

infarct



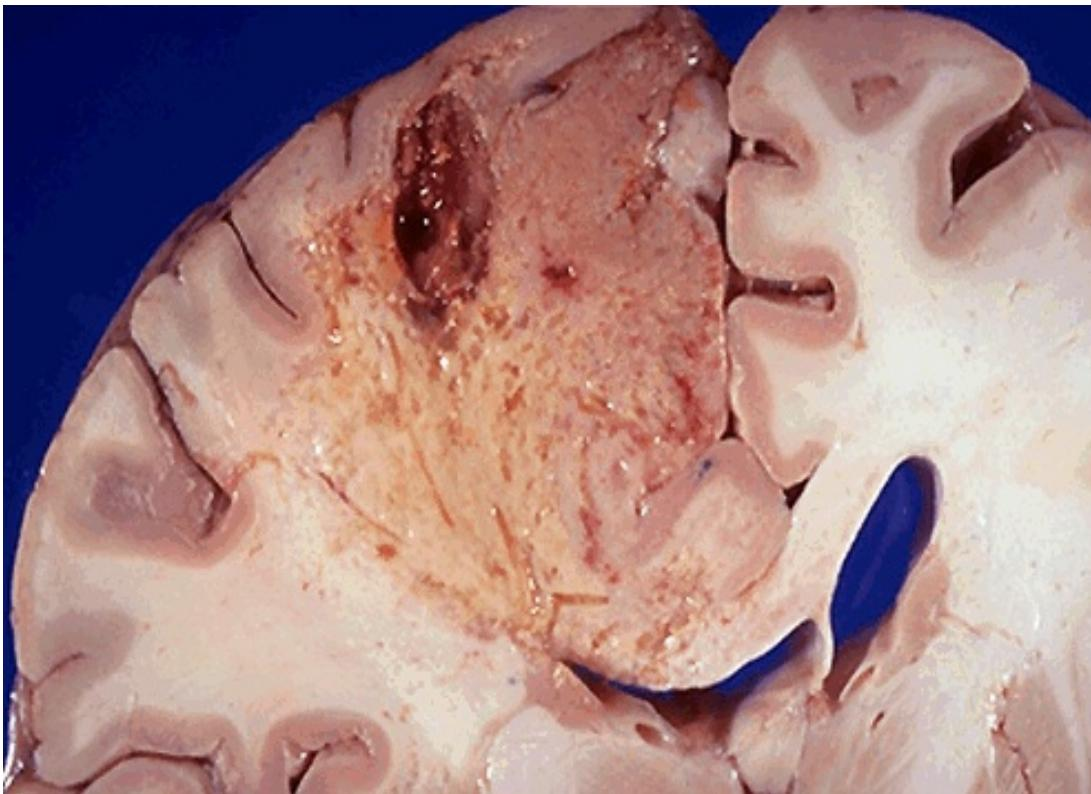

Old infarct



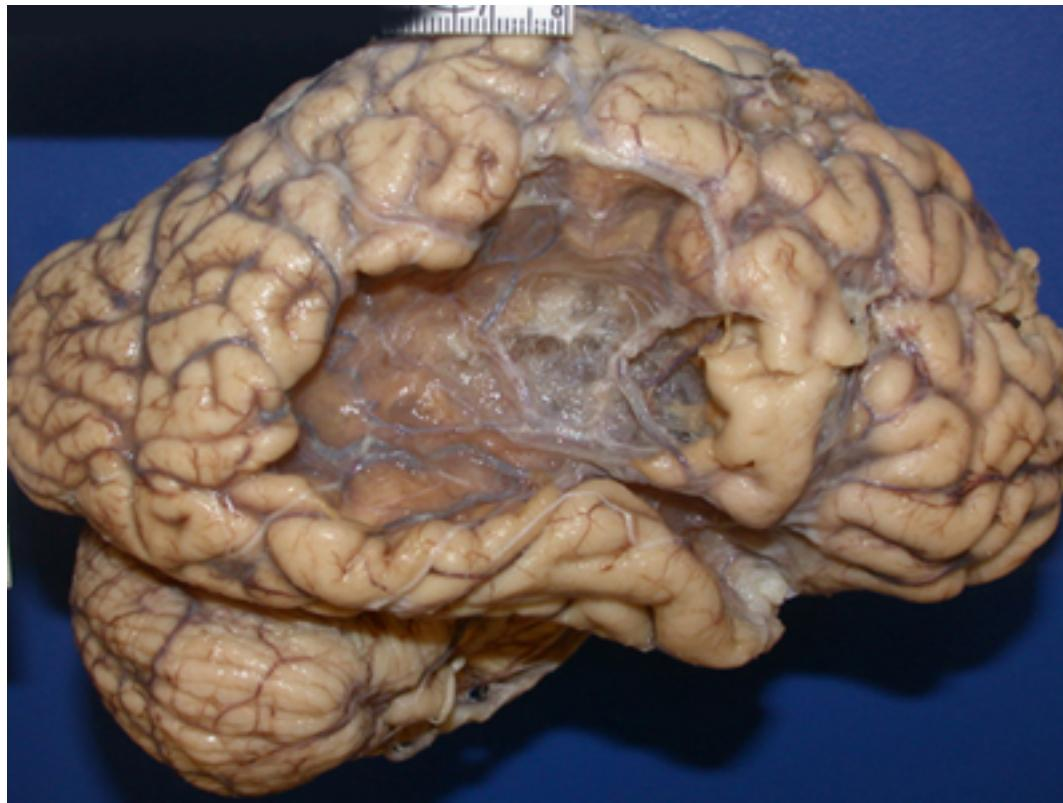

Hyaline arteriolosclerosis



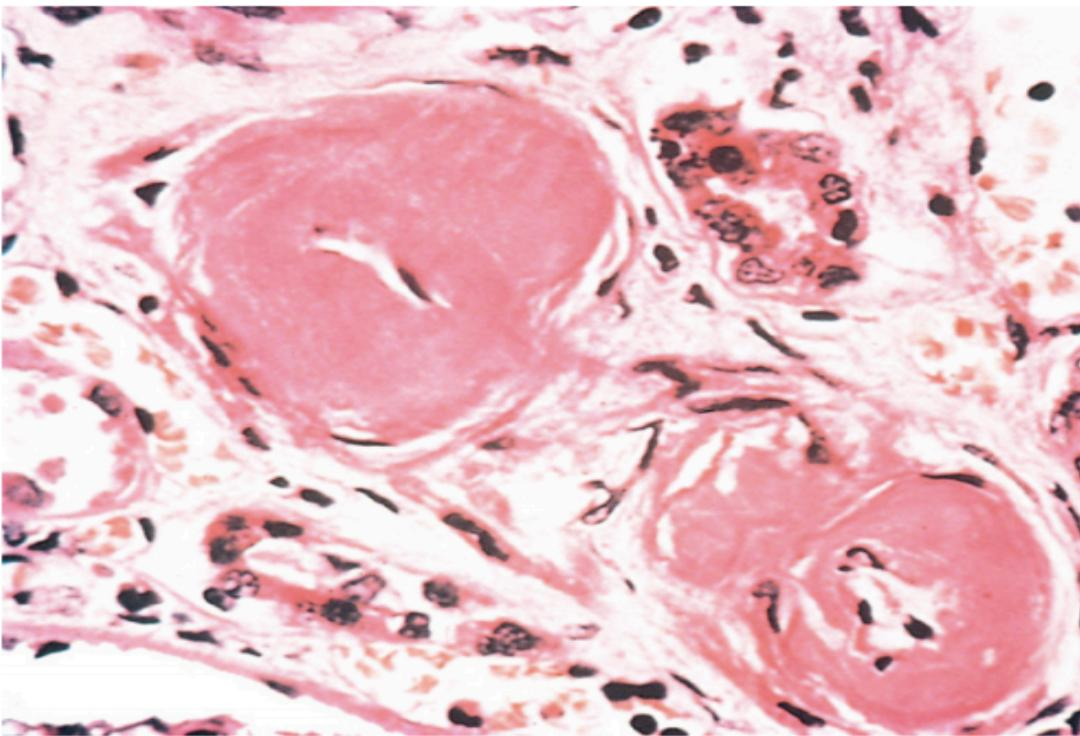

Brain haemorrhage



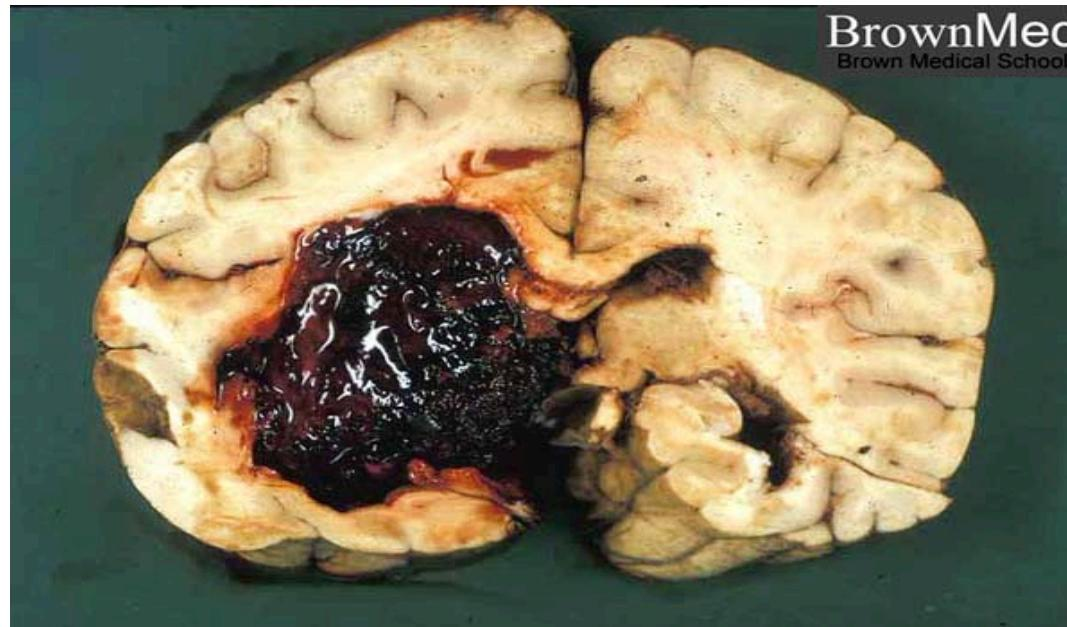

Morphology of AV malformation

- Network of disorganised vascular channels

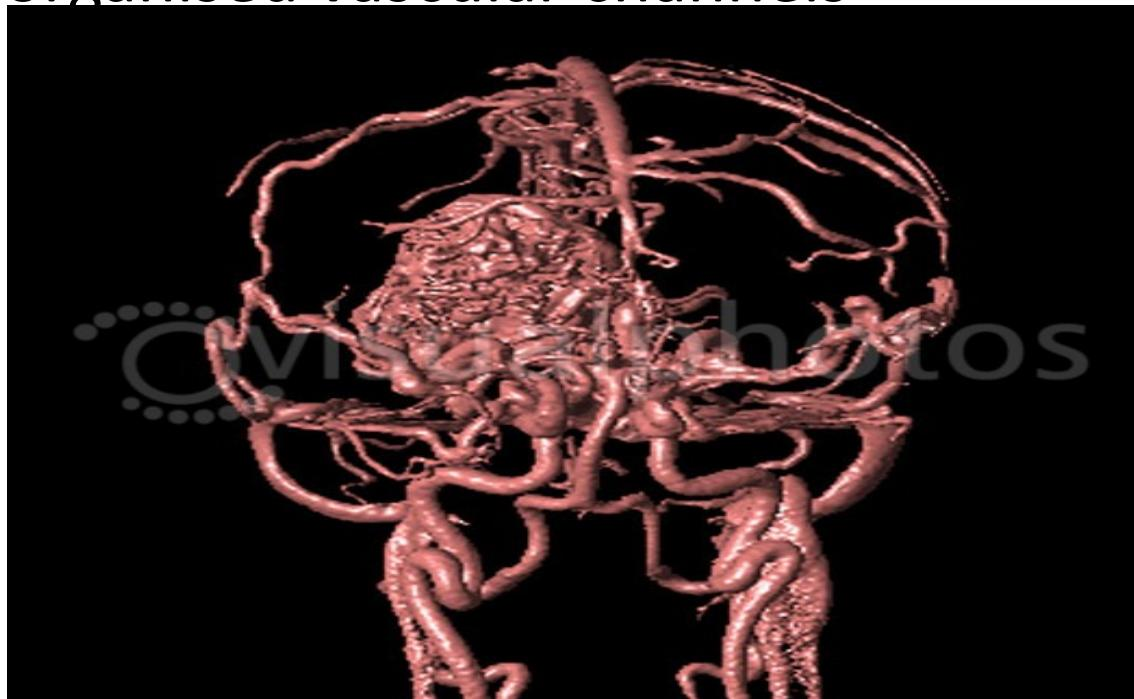

M1360300 [RM] (c) www.visualphotos.com

EM myelin



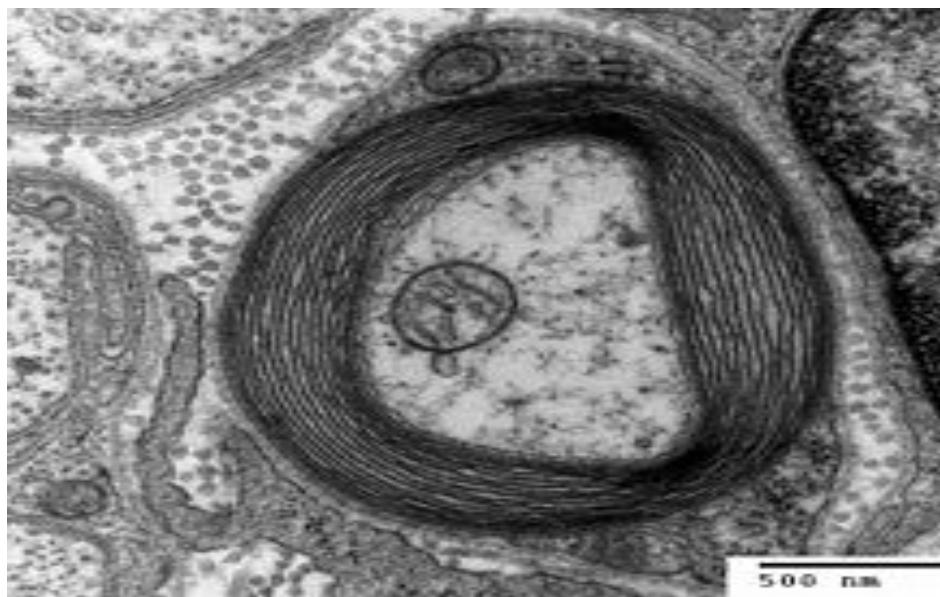

amyloid



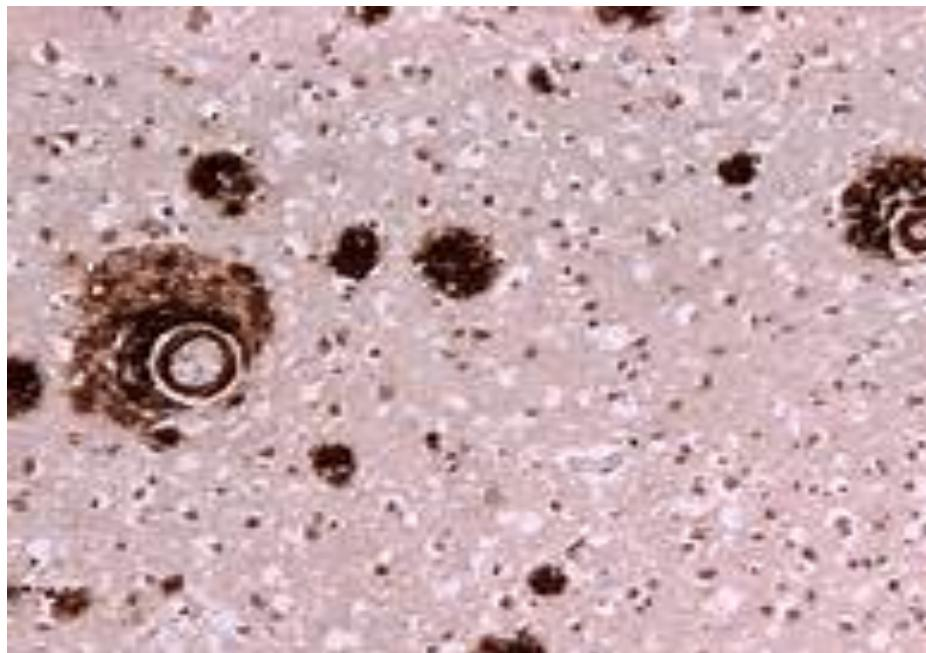

Neurofibrillary tangles



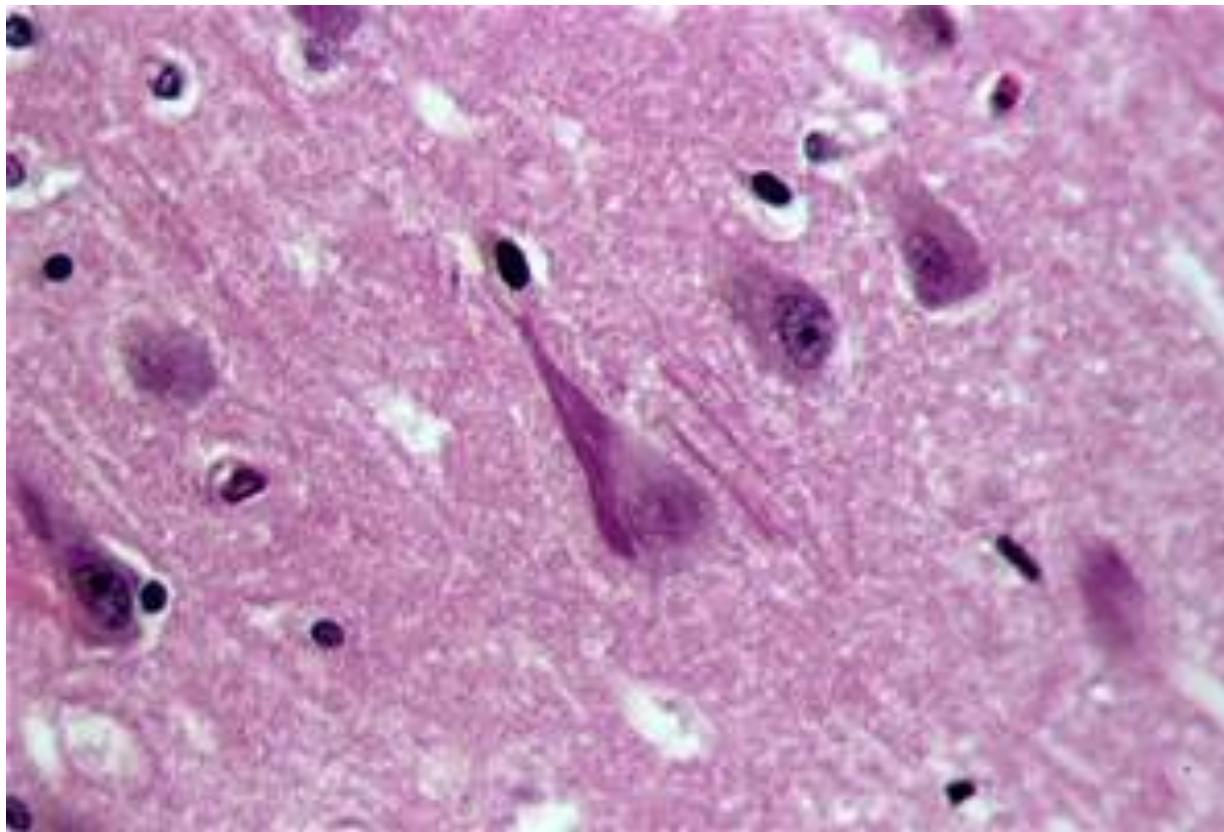

Pick bodies



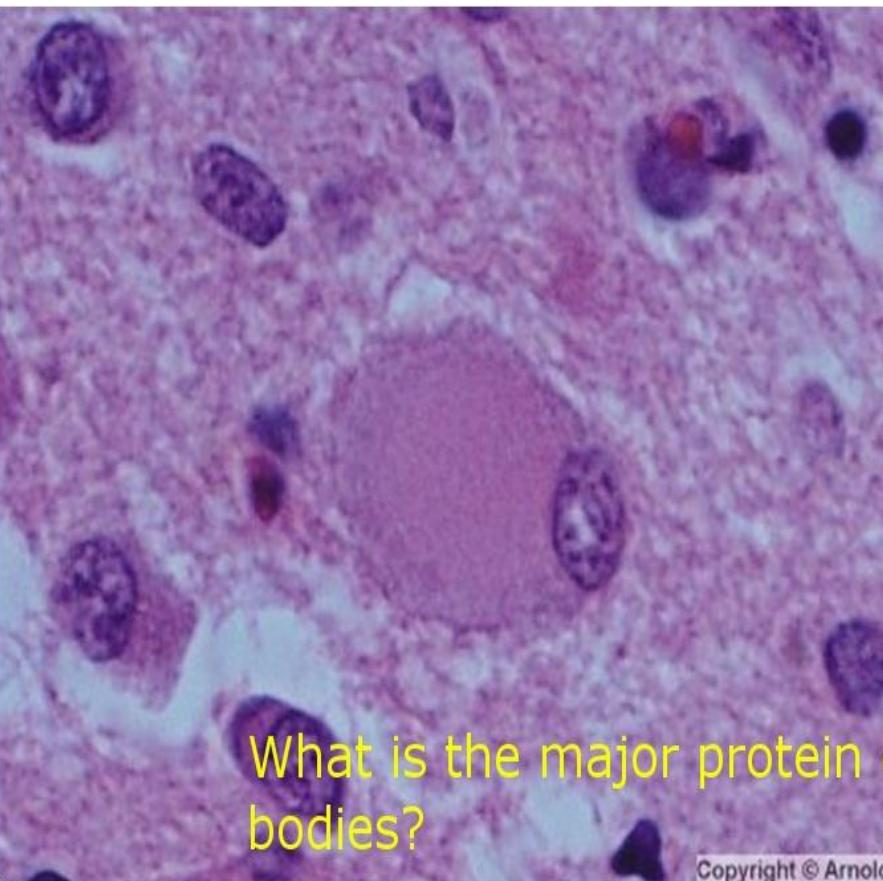

What is the major protein component of Pick bodies?

Copyright © Arnold



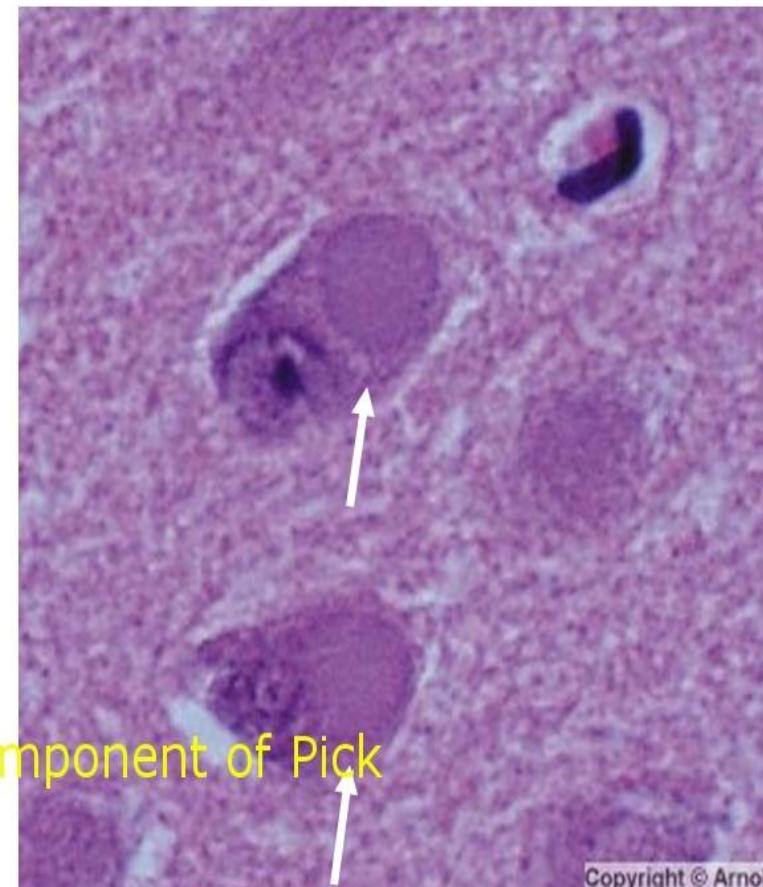

Copyright © Arnold

Pale substantia nigra



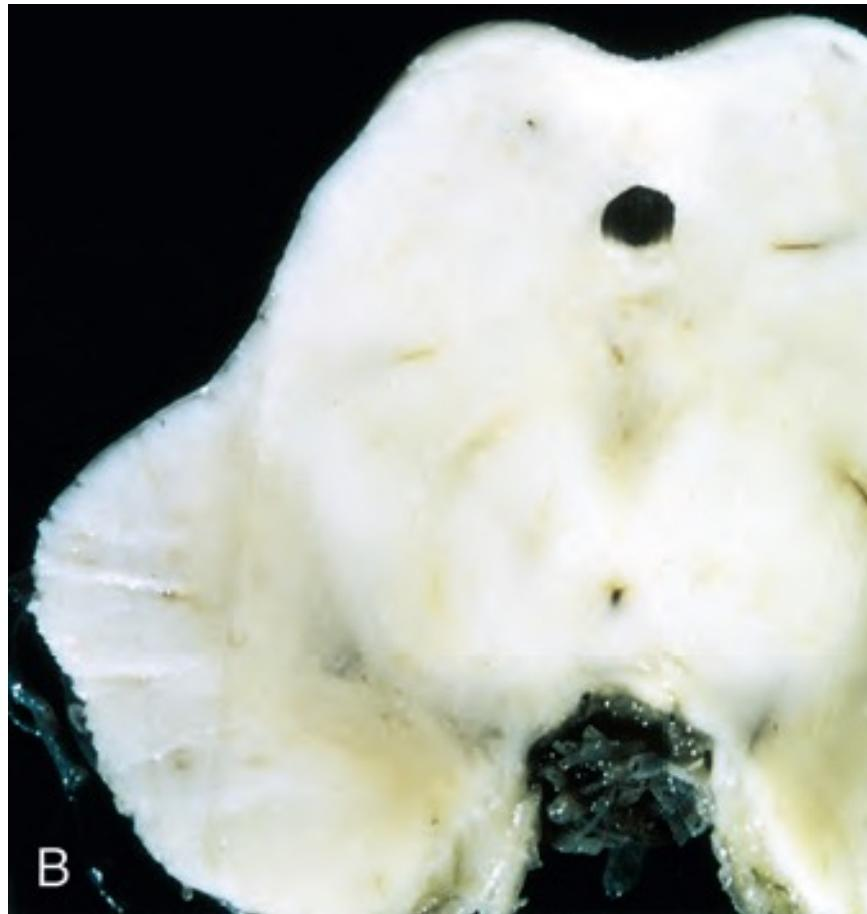

Lewy body

